BRIEF REPORT

Open Access

CrossMark

Keratoconus-like tomographic changes in a case of recurrent interstitial keratitis

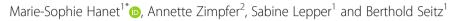

Abstract

Background: The purpose of this report was to describe a single case of recurrent interstitial keratitis in a young patient leading to keratoconus-like corneal changes.

Results: Over the 2 years follow-up, the patient developed clinical signs of keratoconus with Vogt's striae, Fleischer Ring and paracentral stromal thinning in the affected eye only. The tomographic measurements revealed a rapid reduction of corneal thickness from 581 to 303 µm and an irregular steepening of the pathological cornea. True net corneal power increased from 42.8 to 48.8 dioptres (D) and maximal power of the anterior surface from 44.9 to 66.9 D. Best-corrected visual acuity (BCVA) decreased from 20/20 to 20/200. A penetrating excimer laser keratoplasty was performed to restore vision and corneal stability.

Conclusion: Keratoconus-like changes can occur in young patients with recurrent interstitial keratitis and request corneal transplantation.

Keywords: Keratoconus, Interstitial keratitis, Inflammation

Findings

Introduction

Keratoconus is a degenerative disorder of the cornea associated with corneal thinning and ectasia that leads to refractive errors and impaired vision. It is mostly bilateral, typically affects adolescents or young adults and may progress until the third or fourth decade of life, when it usually arrests [1].

The pathophysiology of keratoconus is complex and still remains unclear.

Recent studies revealed the probable influence of inflammatory mechanisms in the pathogenesis of keratoconus and emphasises the importance of controlling inflammation to prevent progression of the disease [2–4].

Infectious keratitis can cause topographic changes resulting in visual impairment. This phenomenon was recently investigated, and tomographic measurements of post-infected corneas revealed different patterns of corneal aberrations including protrusion keratoconus-like patterns [5, 6].

¹Department of Ophthalmology, Saarland University Medical Center, 66424 Homburg, Saar, Germany In support of these considerations, we report the case of a young patient with clinical manifestations of corneal inflammation, who developed strictly unilateral keratoconus-like changes in the affected eye.

Case report

A 27-year-old Caucasian man was referred to our center with complaints of persistent blurred vision on the left eye. He was treated with corticoid eye drops and systemic acyclovir tablets for the past 2 months on the suspicion of herpetic keratitis. No other ophthalmological pathology or systemic disease was documented.

On initial presentation, he had a best-corrected visual acuity (BCVA) of 20/20 in both eyes. His refraction was – 3.25 sphere/– 0.50 cylinder at 180° in the right eye and – 3.50 sphere/– 1.00 cylinder at 175° in the left eye. The slit lamp examination revealed a hazy opacification of the deep stroma in the inferior nasal part of the left cornea with endothelial deposits (Fig. 1). Tomographic measurements (Oculus-Pentacam HR) revealed maximal anterior, posterior and mean total keratometry values from 44.9, – 6.1 D and 42.8 D respectively, and a minimal corneal thickness of 581 μ m on the left eye. Optical coherence tomography (Casia SS-100, Tomey) showed a deep stromal hyperreflexity in the corneal center of the



© The Author(s). 2018 **Open Access** This article is distributed under the terms of the Creative Commons Attribution 4.0 International License (http://creativecommons.org/licenses/by/4.0/), which permits unrestricted use, distribution, and reproduction in any medium, provided you give appropriate credit to the original author(s) and the source, provide a link to the Creative Commons license, and indicate if changes were made.

^{*} Correspondence: msophiehanet@hotmail.com

Full list of author information is available at the end of the article

left eye. The endothelial cell count with specular microscopy (Tomey EM-3000) was minimally reduced to 2408 cells/mm² in the left eye in comparison with the right eye (2525 cells/mm²). Blood analyses showed resolved VZV and HSV infections (enzyme-linked immunosorbent assay, ELISA), resolved CMV infection (electrochemiluminescence immunoassay, ECLIA) and hepatitis B immunity (ECLIA). No active infection (incl. borrelia) or systemic inflammation could be found; thorax radiology was without pathology.

OS

OD

436 430

410 424

B

.2

D

•2

а

С

10.0

Based on the clinical diagnosis of non-necrotising stromal keratitis of presumed herpetic origin, we treated the patient with corticoid eye drops, ganciclovir eye gel and acyclovir tablets. During the 2-year follow-up of the patient, relapses occurred with reduction of the therapy, which required regular increases of the frequency of topical therapy application or temporary use of systemic steroid.

Despite regular controls and therapy adaptation, clinical examinations showed keratoconus-like changes with Vogt's striae, incomplete Fleischer Ring and signs of paracentral stroma thinning on the left eye, starting 1 year after onset of the disease. Two years after presentation, BCVA of the affected eye was reduced to 20/200; maximal anterior, posterior and true net powers had increased to 66.9, - 8.1 and 48.8 D respectively; minimal corneal thickness decreased to 303 µm; and optical coherence tomography showed a cone-shaped bulge of the paracentral cornea with increased stromal hyperreflexivity (Figs. 2, 3 and 4, Table 1).

An excimer laser supported penetrating corneal transplantation was carried out at this point on the left eye.

Pathological analyses of the excised cornea showed a chronic (stromal) interstitial keratitis with stromal scarring, edema and myofibroblastic activation of stromal cell (Fig. 5a–c). In special stains (Congo red, Grocott-Gomori's, PAS, Gram) and in situ hybridization, the presence of fungus, borrelia, cytomegalie virus, herpes simplex virus (type I and II) or EBV were excluded. Three months after

R

D

massis

Q

OS

OD

OS

OD

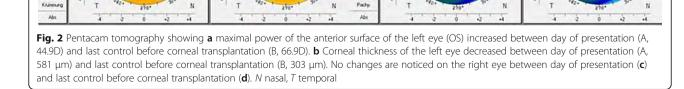

900 10 #

h

OS

OD

42.4 42.8

416 410 424

430

A

С

•2

4 9

(orbaticke

Horbaddeke

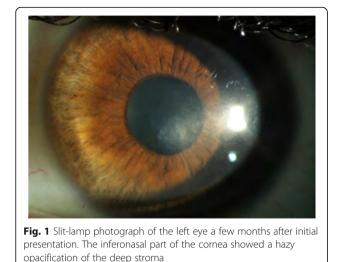

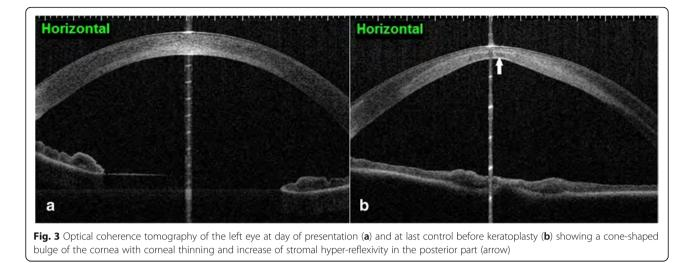

transplantation, the patient recovered a BCVA of 20/32 on the left eye and no recurrence was observed to date.

Discussion

Originally, keratoconus was presented as a noninflammatory disorder affecting primarily young men, usually bilateral and leading to visual impairment. Although the pathogenesis of keratoconus remains poorly understood, multiple studies revealed the importance of inflammation in the progression of the disease and a recent consensus was to consider keratoconus an inflammatory disease [3, 4]. Accordingly, novel therapeutic approaches aiming to prevent keratoconus progression through reduction of inflammation were evaluated. The topical application of immune-modulator

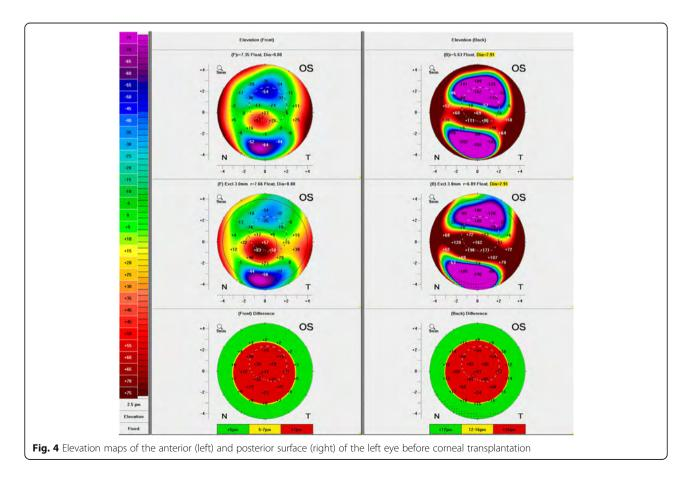

Table 1 Evolution of the left eye

		Month 0	Month 4	Month 11	Month 16	Month 19	Month 22
BCVA		20/20	20/20	20/20	20/100	20/200	20/200
Pachymetry at the thinnest point (μ m)		581	n.a.	511	427	360	303
Power of the anterior surface (dpt)	K1	43.3	43.2	42.7	44.8	44.2	49.0
	K2	44.4	44.4	43.2	46.1	47.0	52.3
	Kmax	44.9	44.8	45.5	49.4	59.3	66.9
Power of the posterior surface (dpt)	K1	- 6.0	- 5.5	- 6.4	- 6.7	- 8.0	- 7.8
	K2	- 6.2	- 5.8	- 5.9	- 6.3	- 7.3	- 8.4
	Kmax	- 6.1	- 5.6	- 6.1	- 6.5	- 7.6	- 8.1
True net power (dpt)	Km	42.8	43.2	41.7	44.2	44.1	48.8

K1 power of the steep meridian, K2 power of the flat meridian, Kmax maximal corneal power, Km mean keratometry measure, n.a. not available

cyclosporine A demonstrated encouraging results in a small amount of keratoconus patients [2].

Eye rubbing, atopy or contact lens wear were also revealed as risk factors in clinical and experimental studies, suggesting the role of environmental aspects [7–9]. As eye rubbing showed to be associated with increased levels of proinflammatory mediators in tears, its influence on keratoconus may be related to pro-inflammatory effect [7]. Keratoconus has also been associated with metabolic disorders of the urea cycle [10] and thyroid gland dysfunction [11]. Multiple studies support the influence of genetic components in the pathogenesis of the disease [9, 12].

In recent studies, the effect of infectious keratitis on corneal topography was investigated [5, 6]. The topographic changes due to infectious keratitis seem to depend on the location of the inflammation and the healing response of the host. Although asymmetric patterns appeared to be the most common, protrusion patterns were also revealed [5]. The pathogenesis of these changes has not been elucidated yet, but the first patterns may be associated to stiffening of the inflamed cornea due to a predominance of scarring process, whereas the second, keratoconus-like patterns would arise through stromal melting. Optical aberrations caused by topographic changes of the cornea were revealed, as well as corneal opacification, to be responsible for visual impairment following infectious keratitis [5].

Our patient had no systemic disease or familial history of keratoconus. He developed rapid keratoconus-like corneal changes on the eye with recurrent inflammatory manifestations but no clinical signs of keratoconus in the other eye. This clinical case may support the essential role of inflammation in the development and progression of keratoconuslike ecstasies. Although the cause remains unclear, the rapidity of the progression of keratoconus in this case could be related to the age of the patient, which correlates with the usual onset of the disease.

This case demonstrates that keratitis may lead to keratoconus-like corneal changes and supports the hypothesis of a causative link between recurrent inflammatory process and the development of keratoconus. It provides additional arguments towards the use of stronger anti-inflammatory medications or immunosuppressive drugs such as cyclosporine in similar cases to prevent corneal ectasia and corneal transplantation.

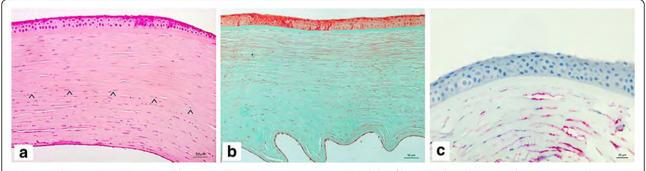

Fig. 5 a–c Chronic (stromal) interstitial keratitis. a The cornea is edematous and slightly infiltrated by lymphocytes and monocytes in the posterior part (arrowheads) (haematoxylin-eosin, \times 20). b Masson-Goldner stain shows increase of irregular collagen bundles in the middle and deep stromal parts (\times 20). c Myofibroblastic activation of stromal fibrocytes are highlighted by CD34 immunohistochemistry (\times 20)

Funding

No funding sources.

Authors' contributions

MSH collected the data and wrote the main manuscript text. All authors read and approved the final manuscript.

Consent for publication

An informed consent for publication was obtained from the patient.

Competing interests

The authors declare that they have no competing interests.

Publisher's Note

Springer Nature remains neutral with regard to jurisdictional claims in published maps and institutional affiliations.

Author details

¹Department of Ophthalmology, Saarland University Medical Center, 66424 Homburg, Saar, Germany. ²Institute of Pathology, Saarland University Medical Center, 66424 Homburg, Saar, Germany.

Received: 2 November 2017 Accepted: 13 February 2018 Published online: 07 March 2018

References

- 1. Rabinowitz YS (1998) Keratoconus. Surv Ophthalmol 42:297–319
- Shetty R, Ghosh A, Lim RR, Subramani M, Mihir K, Reshma AR, Ranganath A, Nagaraj S, Nuijts RM, Beuerman R, Shetty R, Das D, Chaurasia SS, Sinha-Roy A, Ghosh A (2015) Elevated expression of matrix metalloproteinase-9 and inflammatory cytokines in keratoconus patients is inhibited by cyclosporine A. Invest Ophthalmol Vis Sci 56:738–750
- Galvis V, Sherwin T, Tello A, Merayo J, Barrera R, Acera A (2015) Keratoconus: an inflammatory disorder? Eye (Lond) 29:843–859
- Wisse RP, Kuiper JJ, Gans R, Imhof S, Radstake TR, Van der Lelij A (2015) Cytokine expression in keratoconus and its corneal microenvironment: a systematic review. Ocul Surf 13:272–283
- Shimizu E, Yamaguchi T et al (2017) Corneal higher-order aberration in infection keratitis. Am J Ophthalmol 175:148–158
- 6. Kashizuka E, Yamaguchi T et al (2016) Corneal higher-order aberrations in herpes simplex keratitis. Cornea Epub ahead of prints
- Ioannidis AS, Speedwell L, Nischal KK (2005) Unilateral keratoconus in a child with chronic and persistent eye rubbing. Am J Ophthalmol 139:356–357
- Galvis V, Tello A, Carreño NI, Berrospi RD, Niño CA (2017) Risk factors for keratoconus: atopy and eye rubbing. Cornea 36:1
- Gordon-Shaag A, Millodot M, Shneor E, Yutao L (2015) The genetic and environmental factors for keratoconus. Biomed Res Int. https://doi.org/10. 1155/2015/795738
- Stachon T, Kolev K, Flaskó Z, Seitz B, Langenbucher A, Szentmáry N (2017) Arginase activity, urea, and hydroxyproline concentration are reduced in keratoconus keratocytes. Graefes Arch Clin Exp Ophthalmol 255:91–97
- Thanos S, Oellers P, Zu Hörste M, Prokosch V, Schlatt S, Seitz B, Gatzioufas Z (2016) Role of thyroxine in the development of keratoconus. Cornea 35:1338–1346
- Nowak DM, Gajecka M (2011) The genetics of keratoconus. Middle East Afr J Ophthalmol 18(1):2.

Submit your manuscript to a SpringerOpen[®] journal and benefit from:

- Convenient online submission
- Rigorous peer review
- Open access: articles freely available online
- High visibility within the field
- Retaining the copyright to your article

Submit your next manuscript at > springeropen.com